**International Journal of Clinical Case Studies &** 

**Reports** 

IJCCSR, 2(2): 114-118 www.scitcentral.com



**Case Report: Open Access** 

# Unusual Gingival Metastasis in a Patient with Renal Cell Carcinoma and Multiple Metastases

Maria Athina Tsitsika, Ioannis Melakopoulos, Dimitra Katsani, Dimitrios Kantianis, Ioanna Themeli, Lina Hadjiyiassemi ,Georgios Rigakos and Evangelia Razis<sup>\*</sup>

\*Hygeia Hospital, Greece.

Received February 24, 2020; Accepted March 6, 2020; Published May 25, 2020

## ABSTRACT

Metastatic lesions to the gingiva are rare. Lung, prostate and rectal carcinoma are the most common primary tumors with a gingival mass as a presentation of metastatic disease. The following report describes an unusual case of gingival masses in a patient with renal cell carcinoma with concomitant lung, bone, liver, meningeal, muscle and adrenal gland metastases. The sudden appearance of lesions in the head and neck region should always raise suspicion in a patient with a history of cancer that rarely metastasizes to this site.

Keywords: Renal cell carcinoma, Gingiva, Metastasis; Oral metastasis

Abbreviations: RCC: Renal cell carcinoma; UN: United Nations; CSF: Cerebrospinal Fluid; MRI: Magnetic Resonance Imaging; ENT: Ear, nose and throat

# INTRODUCTION

Metastatic tumors to the oral cavity are uncommon and represent around 1% of all oral cavity malignancies [1]. However, oral metastases may occasionally be the first presentation of an otherwise undiagnosed malignancy at a distant site [2]. The clinical manifestation of the metastases varies between different locations in the oral region. Most of them are located on the jaw bones whereas the metastatic lesions located on the mucosa represent less than 33% of oral metastases [3]. In the gingiva, most patients complain of local bleeding, a growing lump in the mouth, and pain which developed over short period. Often these symptoms resemble those of a benign hyperplastic lesion like granuloma or fibroma [4].

Renal cell carcinoma (RCC) is the most common type of kidney cancer in adults. It accounts for approximately 3% of adult malignancies and 90-95% of neoplasms arising from the kidney. In the U.S, there were approximately 65,340 cases of RCC and 14,970 deaths due to kidney cancer in 2018 [5]. This type of malignancy occurs in men twice as often as in women. RCC occurs usually between the 6th and 8th decade and it is rare in patients younger than 40 years old [6]. RCC is the third most common carcinoma to metastasize to the oral cavity in females and the second most common in males [1]. Within the oral cavity, RCC is primarily metastatic to the tongue [7].

# CASE PRESENTATION

We report here in the case of a 65-year-old female who presented with a complaint of pain in the vertebral column at the emergency department in 2016. Her past medical history comprised of appendectomy, cholelithiasis and thyroid nodules.

In February 2016, the patient was diagnosed with a mass in the right kidney (11.5x7cm) with a bone metastasis to T11 and multiple lung nodules. A vertebral fusion (T10-T12) was performed together with right nephrectomy and adrenal gland excision. The pathology report confirmed a RCC carcinoma grade III. Subsequently, a lesion was found also on the right femur and she underwent radiotherapy (total dose 27Gy) to the bone lesions.

In the beginning of July 2016, the patient was started on

**Corresponding author**: Evangelia Razis, Third Department of Medical Oncology, Hygeia Hospital, 4 Erythrou Stavrou Str. & Kifisias Av. 151 23 Marousi, Athens, Greece, Tel: +306932405390, +302106867165; E-mail: ERazis@hygeia.gr

**Copyright:** ©2020 Tsitsika MA , Melakopoulos I , Katsani D , Kantianis D , Themeli I, et al. This is an open-access article distributed under the terms of the Creative Commons Attribution License, which permits unrestricted use, distribution, and reproduction in any medium, provided the original author and source are credited.

nivolumab and denosumab. She completed 10 cycles till April 2017 when she had disease progression. A lesion was found on the liver and the lung nodules increased in size and number. The therapy was changed to pazopanib while she remained on denosumab. She continued till May 2018, when she presented with disease progression in bones. A new therapy with cabozatinib and denosumab was initiated. Throughout these years, the patient was fully active as a physician for the UN.

In January 2019, a 7 mm mass was found in the right nephrectomy bed. The patient continued with her previous therapy until July 2019, when she noticed a mass in the oral cavity on the left side in the buccal mucosa of the retromolar trigone. After a consultation with her dentist, she started antibiotic therapy and stopped the targeted therapy. Due to persistent pain and numbness in the region of the mandible and speech difficulties, the patient visited a maxillofacial surgeon.

On physical examination, a soft mass with a smooth surface was seen in the oral cavity involving the left side buccal mucosa, measuring  $2.7 \times 0.8 \times 0.9$  cm. Blood and serum biochemistry examinations were within normal limits. The possibility of a medication related osteonecrosis of the jaw, attributed to the use of antiangiogenics with bone remodelling agents, was entertained, but one would have expected exposed bone, that was not present in this case.

Instead, the lesions were irregular growths. Gingival hypertrophy and an ingrown 3rd molar were considered. Due to the recent use of agents known to cause osteonecrosis of the jaw, invasive techniques were initially deferred, but once the diagnosis was suspected, a biopsy was scheduled. An excisional biopsy of the lesion located on the left side of the oral mucosa was performed (**Figure 1**) which was positive for metastasis from clear cell RCC (**Figures 2-7**).

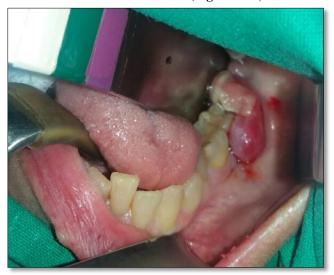

Figure 1. Metastatic lesion on the left side during excision biopsy.

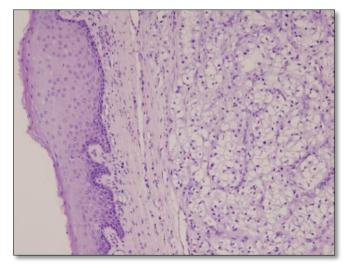

**Figure 2.** Buccal mucosa with infiltration of the lamina propria by a clear cell.

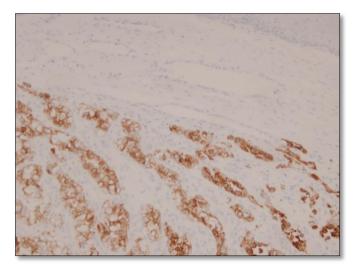

Figure 3. CK8 Epitheloid Neoplasm.

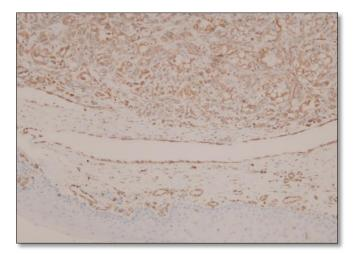

Figure 4. Vimentin.

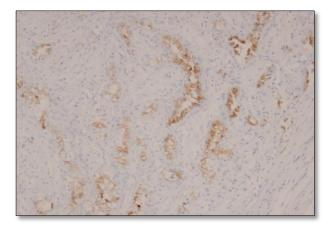

Figure 5. RCC.



Figure 6. Pax-8.

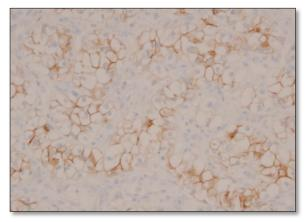

Figure 7. CD10.

Because she had persistent symptoms of right hip pain and mobility difficulties, she underwent a spinal and brain MRI with findings suspicious for meningeal spread of the disease, but CSF cytology was negative although CSF protein was elevated at 55.6 mg/dL. Furthermore, the abdominal MRI revealed lesions in the area of the right adrenal gland, on the left adrenal gland, in the paraspinal soft tissues and in the pulmonary bases bilaterally. The patient was started on axitinib in July 2019. In the first weeks of therapy, a new lesion appeared on the right side of the oral cavity but by September 2019, complete remission of the mass on the left side was reported (**Figure 8**) and significant reduction in the size of the one located on the right side (**Figure 9**). Furthermore, the jaw numbness subsided. Her latest MRI in November 2019 showed significant reduction of the lesions on the adrenal gland and the soft tissues, while, milder radioisotope enhancement was evident in the metastatic bone lesions in a bone scan. The patient is in a good clinical condition and since December 2019, the lesion on the right side of the oral cavity is also in complete remission. In January 2020 pembrolizumab was added to the therapeutic regimen due to a new disease progression in bones and lung.

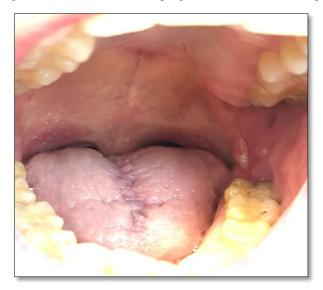

Figure 8. Shrinkage of the lesion on left side.

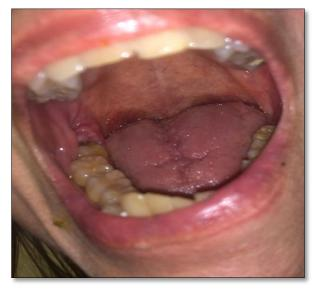

Figure 9. Lesion on right side.

#### DISCUSSION

Oral metastases are uncommon and can occur either to the oral soft tissues or to the jaw bones. The literature suggests that there is a strong association between oral metastases and the presence of teeth (as an important determinant on oral site preference for metastases) and inflammation. Actually, chronically inflamed gingivae can be a favorable environment for tumor cells to colonize and proliferate [1].

Because of its rarity and the lack of extensive literature, gingival metastatic disease usually presents as case reports and case series. The diagnosis of a metastatic lesion in the oral region is challenging, both to the clinician and to the pathologist. Early diagnosis and histological confirmation may lead to the appropriate treatment [8].

The treatment of oral metastases may include surgery, chemotherapy, immunotherapy, radiotherapy and targeted therapy. Choice of treatment is based upon the stage of the disease, the primary location of the tumor and patient related factors such as age. Oral metastases usually occur in the advanced stages of cancers, and the prognosis is usually poor [9]. Due to this, cancer patients with oral lesions deserve careful diagnostic evaluation. Biopsy is always necessary in order to make a definite diagnosis and start the appropriate treatment. Doctors whose role is critical in the prompt identification and management of oral metastases are dentists, ENT and maxillofacial surgeons because they might be the first ones to detect the lesions located in the oral cavity.

Furthermore, in the era of bone remodelling agents and antiangiogenic agents the concern that a biopsy may lead to medication related osteonecrosis of the jaw can lead to misdiagnosis and may hinder physicians from acting promptly.

Another accompanying symptom encountered on this patient was numbness of the jaw. This is a much more frequent symptom usually called frozen chin and associated with leptomeningeal disease or bone metastases in the jaw, described in the literature also as mental nerve neuropathy. Benign or malignant neoplasms can affect the function of the mental nerve causing this symptom. Patients sometimes do not report paresthesia but careful intra oral and extra oral examination reveal altered sensation in the lips and chin [10].

In this patient, the symptom subsided with overall response to therapy and it is unclear whether it was directly associated with the gingival metastases but at the time a spinal tap was performed and the CSF cytology was negative, although imaging was suggestive of leptomeningeal metastases. Interestingly the jaw numbness recurred despite the remission of the oral metastases.

According to an analysis of 673 cases which was published in 2007, [4] it appears that the median onset time of oral metastases after the discovery of the primary tumor is about 40 months. By reviewing the previously reported cases of soft tissue metastases in patients with RCC, it appears that the median onset time is 18 months, although in one third of the cases the metastases can be found before the primary tumor [11]. Most patients presenting with oral metastases are male and the average age at presentation of oral lesions is 60 years. In the majority of the cases, the patients presented with painless local swelling. Two patients presented with severe gingival pain and one with gingivorrhagia and difficulty chewing and swallowing. In the case reports where the oral lesion was found before the primary kidney tumor, the provisional diagnosis of pyogenic granuloma was made [12-20]. In this case report, the gingival lesion appeared 35 months after the initial diagnosis, which is longer than average, the patient was female and her age when the lesion appeared was 65 years old.

Clinical cases that involve metastases to the oral cavity mucosa should be reported due to their rarity in order to alert physicians to their existence.

## REFERENCES

- 1. Hirshberg A, Berger R, Allon I, Kaplan I (2014) Metastatic tumors to the jaws and mouth. Head Neck Pathol 8: 463-474.
- 2. Zachariades N (1989) Neoplasms metastatic to the mouth, jaws and surrounding tissues. J Craniomaxillofac Surg 17: 283-290.
- 3. Irani S (2016) Metastasis to the oral soft tissues: A review of 412 cases. J Int Soc Prev Community Dent 6: 393-401.
- 4. Kavitha M, Vedam V, Ganapathy S (2018) Warning signs and symptoms of oral cancer and its differential diagnosis. J Young Pharm 10: 138-143.
- 5. Siegel RL, Miller KD, Jemal A (2018) Cancer Statistics, 2018. CA Cancer J Clin 68: 7-30.
- 6. Michael A, Toni C (2019) Epidemiology, pathology and pathogenesis of renal cell carcinoma. Uptodate.Com
- Pritchyk KM, Schiff BA, Newkirk KA, Krowiak E, Deeb ZE (2009) "Metastatic Renal Cell Carcinoma to the Head and Neck. Laryngoscopevol 112: 1598-1602.
- Agrawal AA (2015) Gingival enlargements: Differential diagnosis and review of literature. World J Clin Cases 3: 779-788.
- 9. Flanigan RC, Steven C, Joseph C, Maria P (2003) Metastatic Renal Cell Carcinoma. Cur Treat Options in Oncol 385-390.

- Poulias E, Melakopoulos I, Tosios K (2011) Metastatic breast carcinoma in the mandible presenting as a periodontal abscess: A case report. J Med Case Rep 5: 265.
- 11. Thomas AW, Neena A, Guy A (2008) Oral Metastasis of Renal Cell Carcinoma Med Oral Patol Oral Cir Bucal 13: 742-746.
- 12. Ali RAE, Mohamed KEH (2016) Metastatic Clear Cell Renal Cell Carcinoma Presenting with a Gingival Metastasis. Clin Pract 6: 847.
- 13. Lise B, Eric G, Remi C (2019) Multiple gingival metastasis of renal cell carcinoma: A case report. J Oral Med Oral Surg 15.
- 14. Eivazi-Ziaei J, Fakhrgoo A, Estakhri R (2018) Gingival metastasis of renal cell carcinoma. Int J Can Manag.
- 15. Maestre-Rodríguez O, González-García R, Mateo-Arias J, Moreno-García C, Serrano-Gil H, et al. (2009) Metastasis of renal clear-cell carcinoma to the oral mucosa, an atypical location. Med Oral Patol Oral Cir Bucal 14: e601-e604.
- Şahin B, Doruk C, Çelik M, Öztürk E, Güneş S, et al. (2019) Atypical metastasis to the head and neck region: An analysis of 11 patients. Turk Arch Otorhinolaryngol 56: 210-216.
- 17. Van der Waal RI, Buter J, Van der Waal I (2003) Oral metastases: Report of 24 cases. Br J Oral Maxillofac Surg 41: 3-6.
- 18. Thomas AW, Neena A, Petruzzelli GJ (2008) Oral cavity metastasis of renal cell carcinoma: A case report. J Med Case Reports 2: 313.
- 19. Vasilyeva D, Peters SM, Philipone EM, Yoon AJ (2018) Renal cell carcinoma metastatic to the maxillary gingiva: A case report and review of the literature. J Oral Maxillofac Pathol 22: 102-107.
- 20. Hirshberg A, Leibovich P, Buchner A (1993) Metastases to the oral mucosa: Analysis of 157 cases. J Oral Pathol Med 22: 385-390.